

Adult-Onset Ataxia With Neuropathy and White Matter Abnormalities Due to a Novel *SAMD9L* Variant

Martin Paucar, MD, PhD,* Bianca Tesi, MD, PhD,* Saeed Eshtad, PhD, Caroline Eriksson, MSc, Farouk Hashim, MD, Daniel Nilsson, PhD, Kaveh Pourhamidi, MD, PhD, Eva Hellström-Lindberg, MD, PhD, Yen-an T. Bryceson, PhD, and Per Svenningsson, MD, PhD

Correspondence

Dr. Paucar
martin.paucar-arce@sll.se

Neurol Genet 2021;7:e628. doi:10.1212/NXG.0000000000000628

Variants in tumor suppressor genes and in genes encoding DNA repairing proteins are associated with syndromes conferring neurologic features and increased risk for malignancy. The best example for these conditions is ataxia-telangiectasia (AT). A more rare and recent disease is an ataxia-pancytopenia syndrome (ATXPC) associated with heterozygous gain-of-function variants in the tumor suppressor gene *SAMD9L* (MIM 159550). Here, we describe a patient with a complex cerebellar syndrome associated with a novel *SAMD9L* pathogenic variant.

MORE ONLINE

 Video

Case Presentation

A 54-year-old Swedish man presented with progressive gait difficulties, impaired coordination, dizziness, falls, slurred speech, and urinary urgency. Age at onset was 42 years. Later, recurrent episodes with profuse sweating and crawling in both calves started to occur. There was no family history of movement disorders or other neurologic diseases. His mother died of glioblastoma at age 65 years and his father of cardiac disease. His medical history was unremarkable. Examination revealed dysmetria, inability to perform tandem gait, reduced arm swing, dysarthria, positive Romberg test, conjunctival telangiectasias, nystagmus, and *pes cavus* (Video 1). Reflexes were brisk, with mild spasticity in the legs. Muscle tone in the arms, sensation to pinprick, strength, and proprioception were normal, and the Babinski sign was absent, but vibration was reduced in both malleoli. At age 50 years, his Scale for the Assessment and Rating of Ataxia score was 10 p, and 3 years later, it was 11.5 p (range 0–40 points).¹ There were no signs of orthostatism, and the patient denied gastrointestinal symptoms. ENeG and quantitative sensory testing demonstrated a demyelinating sensorimotor neuropathy and elevated thresholds for heat and cold. EMG revealed chronic mild neurogenic abnormalities in the distal leg and arm muscles with no signs of active denervation, whereas motor evoked potential yielded normal findings. A mild symmetric sensorineural hearing loss was found, but the patient does not require hearing aids. Ophthalmologic evaluation, which included optical coherence tomography and eye-bottom examination, demonstrated presbyopia but no evidence of retinal pathology.

Brain MRI with contrast demonstrated marked cerebellar atrophy and confluent periventricular hyperintensities. Additional hyperintensities were found in deep white matter regions that included the corpus callosum's left trunk. There were multiple cysts ranging in size between 1.5 and 3 mm within the hyperintensities and increased T2-weighted signal in the putamen, caudate, and dentate nuclei (Figure). A CT scan ruled out calcifications in the brain. A large

*These authors contributed equally to this work.

From the Department of Clinical Neuroscience (M.P., F.H., K.P., P.S.), Karolinska Institutet; Department of Neurology (M.P., P.S.); Department of Clinical Genetics (B.T., D.N.), Karolinska University Hospital; Department of Molecular Medicine and Surgery (B.T., D.N.); Center for Hematology and Regenerative Medicine (S.E., C.E., E.H.-L.), Department of Medicine, Karolinska Institutet; Department of Pediatric Radiology (F.H.); Department of Neurophysiology (K.P.); Department of Hematology (E.H.-L., Y.T.B.); Department of Immunology and Transfusion Medicine (Y.T.B.), Karolinska University Hospital, Stockholm, Sweden; and Broegelmann Laboratory (Y.T.B.), Department of Clinical Sciences, University of Bergen, Norway.

Go to [Neurology.org/NG](https://www.neurology.org/NG) for full disclosures. Funding information is provided at the end of the article.

The Article Processing charge was funded by the authors.

This is an open access article distributed under the terms of the Creative Commons Attribution-NonCommercial-NoDerivatives License 4.0 (CC BY-NC-ND), which permits downloading and sharing the work provided it is properly cited. The work cannot be changed in any way or used commercially without permission from the journal.



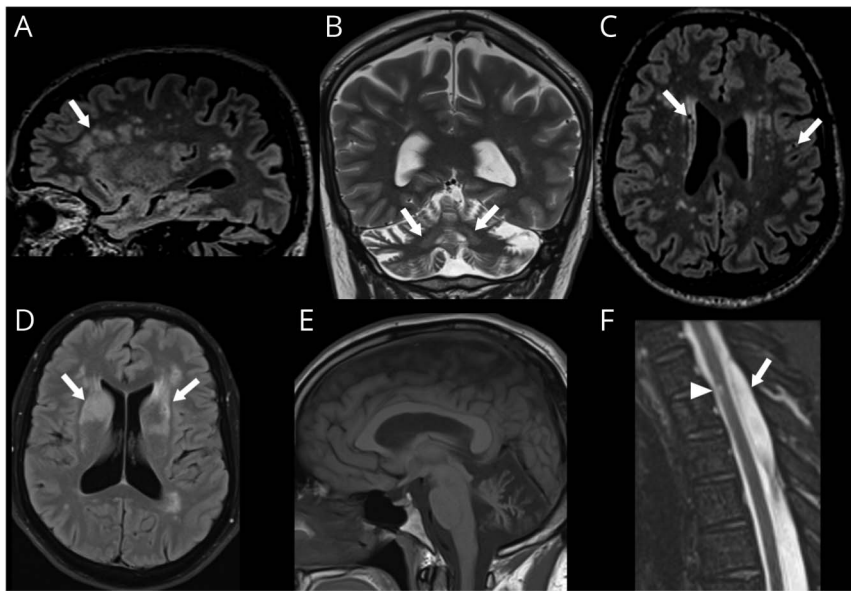

(A) 3D T2 weighted FLAIR sections demonstrate partially confluent periventricular hyperintensities. Hyperintensities are also seen in other white matter locations with frontal predominance in a parasagittal section (arrow). (B) Bilateral hyperintensities are shown in the dentate nuclei in a coronal section (arrows). (C) The axial section demonstrates multiple cysts within the periventricular hyperintensities (arrows). Axial T2 turbo spin echo FLAIR section displays an increased signal in the putamen and caudate nucleus bilaterally (D, arrows). Severe cerebellar atrophy is shown on this parasagittal T1 turbo spin echo section (E). T2 turbo inversion recovery magnitude section demonstrates a large posterior arachnoid cyst with dural ectasia extending from Th1 to L2 levels (F, arrow) and an anterior lesion with possible slight loss of volume at the Th1 level (Arrow head). FLAIR = fluid-attenuated inversion recovery.

posterior arachnoid cyst with dural ectasia was found extending from Th1 to L2 levels which prevented a lumbar puncture. A more subtle dural ectasia was found at C1-C2 and sacral levels but no evidence of spinal cord atrophy. The neuroimaging abnormalities remain unchanged 3 years later. Cobalamin was mildly reduced, but extensive laboratory tests were normal (eTable 1, links.lww.com/NXG/A481). Pathologic nucleotide expansions were ruled out. Blood-derived DNA was investigated by whole genome sequencing (WGS). WGS analysis revealed a heterozygous variant in *SAMD9L* (NM_152703, c.2915T>C p.Ile972Thr), encoding the sterile alpha motif domain containing 9-like protein, present in 19 of 38 sequencing reads. A second variant in *SAMD9L*, c.3229C>T p.Arg1077*, was present in 6 out of 32 reads. Both variants were absent in the gnomAD database. Somatic reversion in hematopoietic cells, by uniparental disomy or *cis* loss-of-function mutations, can resolve the cytopenias otherwise associated with ATXPC^{2,e1}). The patient had a normal complete blood count. Bone marrow aspiration demonstrated normal cellularity, no dysplastic features, and no evidence of acquired mutations indicative of a myelodysplastic syndrome (targeted sequencing by the TruSight panel). Furthermore, the karyotype was normal, and fluorescence in situ hybridization analysis showed no evidence for monosomy 7 or del(7q). Deep sequencing of *SAMD9L* in blood, bone-marrow, as well as fibroblast-derived DNA from a skin biopsy confirmed the germline origin of the *SAMD9L* c.2915T>C variant, whereas the *SAMD9L* c.3229C>T variant as well as another c.3456_3458del (p.Leu1153del) were detected exclusively in blood and bone-marrow from the patient (eTable 2, links.lww.com/NXG/A482). Segregation studies for the germline variant were not possible because both parents were deceased. Stable HEK-293T cell

transfectants with inducible expression of *SAMD9L* variants were generated. *SAMD9L* wild-type and patient-derived variants were readily expressed on induction with doxycycline (eFigure 1A, links.lww.com/NXG/A480). Cellular assays demonstrated that expression of the novel germline *SAMD9L* c.2915T>C p.Ile972Thr variant diminished cell proliferation to similar levels as the previously reported *SAMD9L* p.His880Gln gain-of-function variant (eFigure 1, B and C). Although several truncating *SAMD9L* gain-of-function variants around amino acids 876–889 have been described,^{e2} the *SAMD9L* c.3229C>T p.Arg1077* truncation did not inhibit cell proliferation (eFigure 1C). In other patients, revertant truncations have been positioned at the N-terminus of disease-causing variants. Notably, a construct containing both the disease-causing *SAMD9L* c.2915T>C p.Ile972Thr and somatic c.3229C>T p.Arg1077* variants did not inhibit cell proliferation, revealing that the revertant mutation alleviated in *cis* the pathogenic variant.

Discussion

The presence of revertant mosaicism at high variant allele frequency explains the lack of hematologic phenotype in the patient, indicating that the C-terminus is required for the pathology of the *SAMD9L* c.2915T>C p.Ile972Thr germline variant. In the original publications delineating ATXPC, most patients displayed cerebellar features.^{3,4} However, in subsequent articles, only few patients, most diagnosed as children, with hematologic abnormalities displayed ataxia or neuropathy (~14%).^{5,6,e1,e3,e4,e5,e6} The absence of family history in this case might be due to the germline *SAMD9L* variant c.2915T>C being *de novo* or to reduced penetrance and variable expressivity of neurologic and hematologic signs.^{e1, e7}

The growing spectrum of ATXPC includes white matter abnormalities.²⁻⁸ Cysts or enlarged perivascular spaces have been reported in ATXPC,^{6,7} while dural ectasia along with spinal cord atrophy has been reported only once.⁷ Age at onset, the presence and types of neuropathy, and pyramidal signs^{4,7,8} are variable. In a few instances, telangiectasias retinal thinning and alveolar proteinosis occur in patients with *SAMD9L* variants.^{2,8,e8} Age at onset, phenotype, and slow rate of progression in our case are striking similar to what is seen in variant ataxia-telangiectasia (vA-T). However, the absence of systemic features (immunodeficiency, pulmonary symptoms, endocrinological abnormalities, and intellectual disability) and the type of underlying polyneuropathy differentiate ATXPC from vA-T. Prognosis in ATXPC relies on monitoring for and treating the hematologic abnormalities; thus, a regular follow-up with a hematologist is warranted.

The *SAMD9L* gene product is an interferon-regulated tumor suppressor, with an important role in the regulation of protein synthesis.^{e9-e11} When *SAMD9L* variants are identified in blood, genetic studies in other tissues are needed to distinguish germline from revertant variants. Our case illustrates the importance of C-terminal truncations for disrupting/reversing pathogenic *SAMD9L* variants. The mechanism of neurologic dysfunction in ATXPC remains to be understood. In addition, the unknown is whether revertant mosaicism takes place in the brain and might explain variable expressivity.

Acknowledgment

The authors are grateful to the patient for his kind participation and Cecilia Bungerfeldt for referring the patient and thank Mikael Altun for providing a HA-tagged pENTR4 vector. The authors also acknowledge the support from the Clinical Genomics Stockholm facility at Science for Life Laboratory in library preparation, sequencing, and subsequent bioinformatic analysis.

Study Funding

M. Paucar obtained funding from Region Stockholm and NeuroSweden. B. Tesi and P. Svenningsson have obtained funding from Region Stockholm. S. Eshtad was supported by a postdoctoral grant from the Swedish Children's Cancer Foundation. Research was supported by grants from the Swedish Children's Cancer Foundation, Cancer Foundation, and Knut and Alice Wallenberg Foundation to Y. Bryceson.

Disclosure

The authors report no disclosures. Go to Neurology.org/NG for full disclosures.

Publication History

Received by *Neurology: Genetics* April 28, 2021. Accepted in final form August 24, 2021.

Appendix Authors

Name	Location	Contribution
Martin Paucar, MD, PhD	Karolinska University Hospital and Karolinska Institutet, Stockholm, Sweden	Patient care and investigation, study concept and planning, analysis and interpretation of clinical data, and writing the first draft
Bianca Tesi, MD, PhD	Karolinska University Hospital and Karolinska Institutet, Stockholm, Sweden	Study concept and planning, analysis and interpretation of genetic data and mosaicism, and writing a revised draft
Saeed Eshtad, PhD	Karolinska Institutet, Stockholm, Sweden	Experiment with transfected cells, Western blots for <i>SAMD9L</i> , and editing of the article
Caroline Eriksson, MSc	Karolinska University Hospital, Stockholm, Sweden	Experiment with transfected cells, Western blots for <i>SAMD9L</i> , and editing of the article
Farouk Hashim, MD	Karolinska Institutet and Karolinska University Hospital, Stockholm, Sweden	Interpretation of neuroimaging data and editing of the article
Daniel Nilsson, PhD	Karolinska Institutet and Karolinska University Hospital, Stockholm, Sweden	Interpretation of genetic data and editing of the article
Kaveh Pourhamidi, MD, PhD	Karolinska Institutet and Karolinska University Hospital, Stockholm, Sweden	Interpretation of neurophysiologic tests and editing of the article
Eva Hellström-Lindberg, MD, PhD	Karolinska Institutet and Karolinska University Hospital, Stockholm, Sweden	Patient care, hematologic workup, study concept and planning, and editing of the article
Yenan T. Bryceson, PhD	Karolinska Institutet and Karolinska University Hospital, Stockholm, Sweden; University of Bergen, Norway	Study concept and planning for experimental evaluation of genetic variants, supervision, and major editing of the article
Per Svenningsson, MD, PhD	Karolinska University Hospital and Karolinska Institutet, Stockholm, Sweden	Supervision, analysis and interpretation of clinical data, and editing of the article

References

- Schmitz-Hübsch T, du Montcel ST, Baliko L, et al. Scale for the assessment and rating of ataxia: development of a new clinical scale. *Neurology*. 2006;66(11):1717-1720.
 - van der Knaap MS, Schiffmann R, Mochel F, Wolf NI. Diagnosis, prognosis, and treatment of leukodystrophies. *Lancet Neurol*. 2019;18(10):962-972.
 - Tesi B, Davidsson J, Voss M, et al. Gain-of-function *SAMD9L* mutations cause a syndrome of cytopenia, immunodeficiency, MDS, and neurological symptoms. *Blood*. 2017;129(16):2266-2279.
 - Chen DH, Below JE, Shimamura A, et al. Ataxia-Pancytopenia syndrome is caused by missense mutations in *SAMD9L*. *Am J Hum Genet*. 2016;98(6):1146-1158.
 - Bluteau O, Sebert M, Leblanc T, et al. A landscape of germ line mutations in a cohort of inherited bone marrow failure patients. *Blood*. 2018;131(7):717-732.
 - Cheah JJC, Brown AL, Schreiber AW, et al. A novel germline *SAMD9L* mutation in a family with ataxia-pancytopenia syndrome and pediatric acute lymphoblastic leukemia. *Haematologica*. 2019;104(7):e318-e321.
 - Thunström S, Axelsson M. Leukoencephalopathy, demyelinating peripheral neuropathy and dural ectasia explained by a not formerly described de novo mutation in the *SAMD9L* gene, ends 27 years of investigations—a case report. *BMC Neurol*. 2019;19(1):89.
 - Vaughan D, Bogdanova-Mihaylova P, Costello DJ, et al. Ataxia pancytopenia syndrome due to *SAMD9L* mutation presenting as demyelinating neuropathy. *J Peripher Nerv Syst*. 2020;25(4):433-437.
- eReferences e1–e11 available at: links.lww.com/NXG/A484.

Neurology[®] Genetics

Adult-Onset Ataxia With Neuropathy and White Matter Abnormalities Due to a Novel *SAMD9L* Variant

Martin Paucar, Bianca Tesi, Saeed Eshtad, et al.

Neurol Genet 2021;7;

DOI 10.1212/NXG.0000000000000628

This information is current as of October 28, 2021

Updated Information & Services	including high resolution figures, can be found at: http://ng.neurology.org/content/7/6/e628.full.html
References	This article cites 8 articles, 3 of which you can access for free at: http://ng.neurology.org/content/7/6/e628.full.html##ref-list-1
Subspecialty Collections	This article, along with others on similar topics, appears in the following collection(s): All Genetics http://ng.neurology.org/cgi/collection/all_genetics Gait disorders/ataxia http://ng.neurology.org/cgi/collection/gait_disorders_ataxia
Permissions & Licensing	Information about reproducing this article in parts (figures, tables) or in its entirety can be found online at: http://ng.neurology.org/misc/about.xhtml#permissions
Reprints	Information about ordering reprints can be found online: http://ng.neurology.org/misc/addir.xhtml#reprintsus

Neurol Genet is an official journal of the American Academy of Neurology. Published since April 2015, it is an open-access, online-only, continuous publication journal. Copyright © 2021 The Author(s). Published by Wolters Kluwer Health, Inc. on behalf of the American Academy of Neurology. All rights reserved. Online ISSN: 2376-7839.

